

## Pictorial Quiz

Sobia Majeed

### Case Scenario

A 60 years old female, known case of diabetes mellitus came with complain of swelling at upper back on right side, for 10 years. Initially it was pea size but suddenly it has attained this size with in the last 4 months with pain and discharge of serous fluid from it. This swelling

consists of raised, everted and ulcerated margins with a firm base as the edges. Swelling is not associated with tenderness and fever.

**What is your diagnosis?**



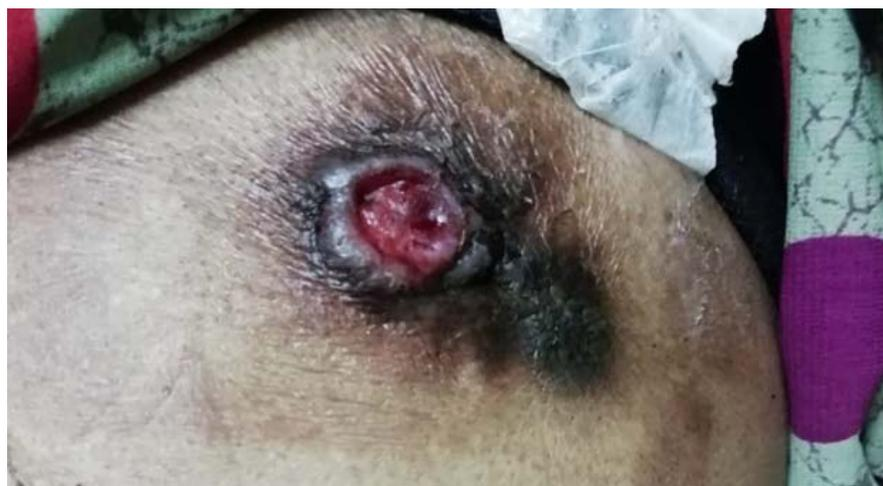

---

Department of Surgery, Unit-II,  
Abbasi Shaheed Hospital

**Correspondence: Dr. Sobia Majeed**  
Department of Surgery Unit-II  
Abbasi Shaheed Hospital, Karachi  
Email: [dr.sobiamajeed@yahoo.com](mailto:dr.sobiamajeed@yahoo.com)  
Date of Submission: 7<sup>th</sup> April 2019  
Date of Acceptance: 10<sup>th</sup> April 2019

**Answer on Page 55**