Pictorial Quiz

Sana Iqbal¹, Mehwash Kashif²

A 60 year old male patient reported to the OPD with the complaint of pain in lower left first mandibular molar for 3 days. The pain was continuous, dull and radiated to the ipsilateral jaw and ear, it aggravated on chewing and was relieved by analgesics. He was a known diabetic and hypotensive and was on medication. Patient was habitual of betel quid and smoking since a long time. Past dental history showed a partial denture on lower anteriors. On examination, the tooth was grossly carious and required extraction. Along with that an asymptomatic mass was evident on left side of tongue. On inspection, it was rounded, pea sized, pink in color, well-circumscribed mass having smooth surface. On palpation, the mass was soft, pedunculated with regular round margins, non-tender and had no bleeding or pus discharge. In the light of history and examination findings, list out your differential diagnosis.

What is your diagnosis?

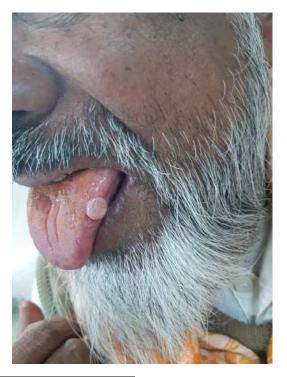

 ¹ Department of Oral Surgery Karachi Medical and Dental College
² Department of Oral Pathology, Karachi Medical and Dental College

Correspondence: Dr. Sana Iqbal Department of Surgery Karachi Medical and Dental College Email:s_taurian@hotmail.com Date of Submission: 7th August 2019 Date of Acceptance: 12th March 2020

Answer on Page 34